



ASST Santi Paolo e Carlo



BIOGEL Protocol —2017 Preliminary clinical results

Clinical case 1:













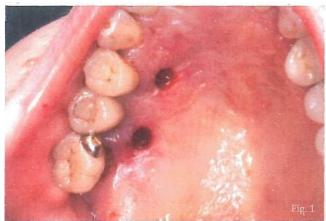

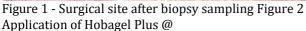

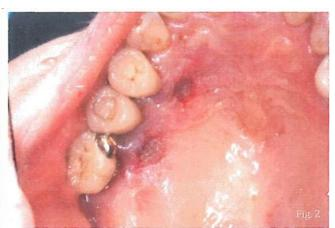

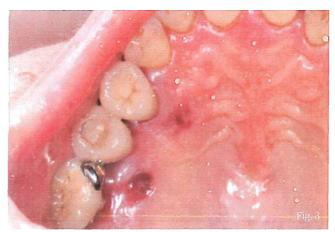

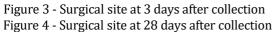

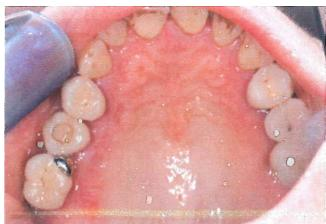

Clinical case

2:

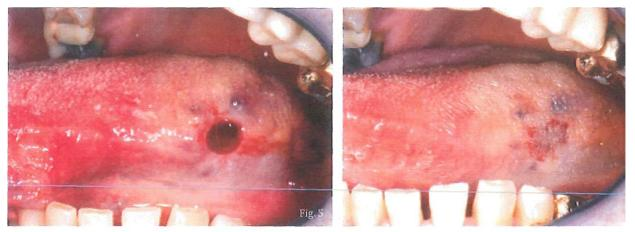

Figura 5 - Sito chirurgico successivamente al prelievo bioptico Figura 6 - Applicazione di Hobagel Plus \circledR

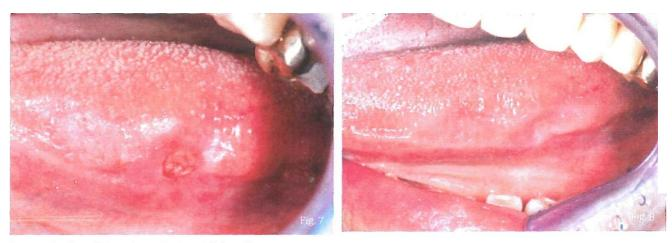

Figura 7 - Sito chirurgico a 3 giorni dal prelievo Figura 8 - Sito chirurgico a 7 giorni dal prelievo

Figure 9 - Surgical site 28 days after collection

Clinical case 3:

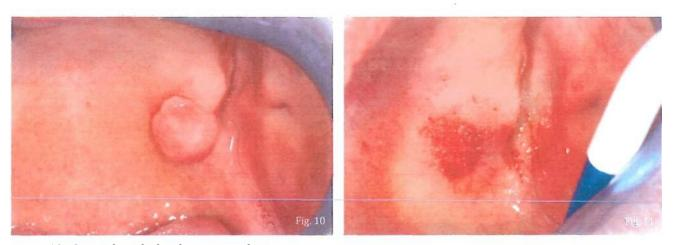

Figure 10 - Surgical site before biopsy sampling Figure 11 - Application of Hobagel Plus @ on the sampling area



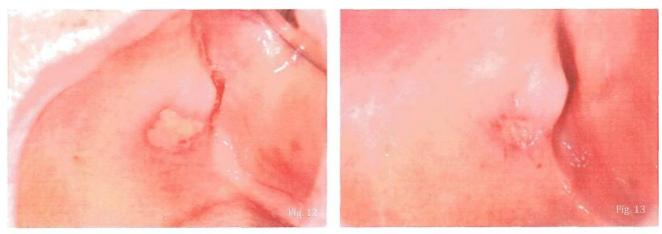

Figure 12 - Surgical site at 3 days after collection Figure 13 - Surgical site at 7 days after collection

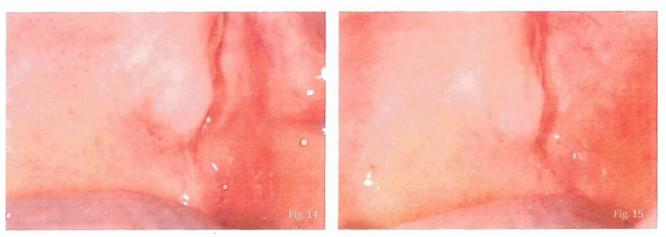

Figure 14 - Surgical site at 21 days after collection Figure 15 - Surgical site at 28 days after collection